

Original Article

Clinical and Histopathologic observations in a cohort of Libyan patients with Oral Lichen Planus

Ali M Elmurtadi^a, Mohamed S H Ingafou^a

ABSTRACT

This study describes the clinical and histological features in a cohort of 72 Libyans with a histologically confirmed oral lichen planus (OLP) seen in the academic department of Oral Medicine & Oral Pathology of dental faculty in Benghazi in the period between 1997 and 2015.

The cases were followed up clinically from the time of first visit up to periods extending from 4-14 years. In addition, serial biopsies were taken (whenever it deemed necessary) for those patients diagnosed with epithelial dysplasia to monitor its behaviour within the lesion. All the epithelial dysplastic changes were found in erosive, atrophic and bullous form, and none was detected in the white keratotic types. Only One case had undergone malignant transformation after 14 years of the first presentation. Most of the cases responded invariably to management by topical corticosteroids, however, systemic corticosteroids were used for short periods in 5 cases, while benzydamine hydrochloride proven to be beneficial for the relief of mild to moderate pain that sometimes associates with OLP.

Key words: dental erosion, children, gender, Libya

INTRODUCTION

Oral lichen planus (OLP) is a mucocu-taneous disease of unknown etiology but has a unique histopathological features ¹. Its worldwide prevalence of 1-2% in general population aged 15 years and above ²⁻⁴.

Oral lesions can occur in any site of the mouth, and invariably involve buccal mucosa and less frequently the tongue, gingiva, palate, labial mucosa and lips. The most common clinical forms include reticular, papular, atrophic, plaque-like, erosive and bullous varieties ^{1,5,6}. In most cases, the diagnosis of OLP can

be made on clinical grounds only, however, it has long been pointed out that oral lichen planus does not always present the classic microscopical features of the disease and that a diagnosis must be made on the basis of correlation of clinical and microscopical evaluation ⁷. Detection of epithelial dysplasia within the OLP lesions may predict higher chances for malignant transformation ⁸. This study describes the clinical presentation of OLP in a cohort of Libyan patients with a histologically confirmed OLP, with a focus on epithelial dysplasia in such lesions.

METHODS

This study describes the clinical and histopathological features of those cases which have been confirmed by histopathological examination. All of these cases were seen in the period from 1997-2015 at the department oral Medicine and Oral Pathology of the faculty of dentistry, Benghazi University. The data regarding the demography of the included cases were retrospectively retrieved from the patients' records in the department; while the clinical presentation of the

^a Professor, Department of Oral Pathology, Oral Medicine, Diagnosis and Radiology. Dental Faculty; Benghazi University, Libya

Corresponding author :

Prof. Mohamed S H Ingafou
Department of Oral Medicine Oral Pathology Diagnosis and Radiology.
Faculty of Dentistry, Benghazi University – Libya
Po Box 9504. Tel +218 (61) 9096045. Fax +218 (61) 9093771
E-mail: Mohamed.ingafou@uob.edu.ly

lesion and follow up were also recorded in the case sheet of the patient each visit. The retrieved slides were reexamined again for the purpose of this study especially to emphasize the evidence of epithelial dysplasia or any malignant transformation. The criteria for considering epithelial dysplasia included:

1. Significantly increased nuclear size (N/C ratio).
2. Cellular pleomorphism.
3. Altered or disturbed epithelial maturation .
4. Nuclear hyperchromasia (Beyond the ranges of normal).
5. More than sporadic foci of premature or abnormal keratinization.
6. Abnormal mitotic figures.
7. Notable intercellular fluid accumulation or edema that accompanies any of the six proceeding parameters.

All the collected data were tabulated and analyzed as shown in the results section.

RESULTS

Age groups

The study comprised 72 cases, 32 males (44.4%) and 40 (55.6%) females with a mean age of 46.1 years (47.6 years for males and 44.9 for females), their age ranged from 18 to 68 years, about 66.2% are aged between 30 to 59 years (Table 1).

Sex distribution of clinical types

The white keratotic types were evenly distributed between the two genders, whereas most of the red (atrophic, erosive and bullous) types were seen in female patients. Consequently, there has been a clear female preponderance for epithelial dysplasia (n=8 cases, 72.7%) in comparison with the males (n= 3 cases, 27.3%) (Table 2).

Site of occurrence of different types of OLP

In many cases, more than one type of OLP co-existed simultaneously at the same site or at different

sites of oral mucosa with other forms of OLP. In this study (for clinical reasons) the erosive form was the most commonly biopsied type. 33 biopsies were taken from buccal mucosa, 5 from labial mucosa and 3 from the tongue. The white reticular lesions was the second mostly biopsied type (n= 16 cases), all of them from buccal mucosa.

The atrophic OLP was seen in only 5 cases, three of them were confined to the buccal mucosa and extended to labial mucosa in one case involving at the same time the lateral aspect of the tongue. 2 cases of bullous lichen planus affected buccal mucosa and labial mucosa while the gingival was involved in 2 cases (Table 3).

Clinical course

The white keratotic lesions are persistent, painless and seldom associate with complains, apart from mild degree of discomfort or roughness of the mucosal surface. In contrary, the red and erosive forms are usually associated with pain symptoms. There was no total resolution of any case in this study, most of them under follow up and few cases ceased to come for different reasons. Malignant transformation was recorded in only one case , which occurred after 14 years from the first presentation.

Dysplastic and malignant changes

None of the white types (reticular type and plaque types) of OLP (n=22 cases) had any dysplastic changes. Similarly, 43 cases of the erosive lesions (n=30 cases) were clear of any dysplastic changes. In the erosive form of OLP, the epithelial dysplasia was detected in 12 cases, 10 of them were mild and in another 2 cases the dysplastic changes was moderate. In atrophic form of OLP there been has moderate epithelial dysplasia (Table 4).

Malignant transformation to squamous cell carcinoma was recorded in only one case (transformation rate= 1.38%) (Table 4).

Table 1: Distribution of different types of OLP according to age groups

Age groups	Reticular	Atrophic	Erosive	Plaque	Bullous	Total
Less than 20	1	0	1	0	0	2
20-29	0	0	4	1	1	6
30-39	5	0	4	0	0	9
40-49	5	2	12	0	0	19
50-59	6	3	9	0	0	18
60-69	3	0	12	1	1	17
More than 69	0	0	1	0	0	1
Total	20	5	43	2	2	72

Table 2: Distribution of different types of OLP according to the sex of the patient

Type	Sex		Total
	Male	Female	
Reticular	12	8	20
Plaque-like	1	1	2
Erosive	18	25	43
Atrophic	1	4	5
Bullous	0	2	2
Total	32	40	72

Table 3: Distribution of cases according to site and type of lichen planus

Site	Reticular	Plaque	Erosive	Atrophic	Bullous	Total
Buccal	16	0	33	3	1	53
Labial	1	0	5	1	1	8
Tongue	3	2	3	1	0	9
Palate	0	0	1	0	0	1
Floor of mouth	0	0	1	0	0	1
Total	20	2	43	5	2	72

Table 4: Distribution of cases according to type of OLP and degree of epithelial dysplasia (ED)

	Reticular	Erosive	Atrophic	Plaque	Bullous	Total
Mild epithelial dysplasia	0	10	0	0	1	11
Moderate epithelial dysplasia	0	2	1	0	0	3
Severe epithelial dysplasia	0	0	0	0	0	0
squamous cell carcinoma	0	1	0	0	0	1
Total	0	13	1	0	1	15

Table 5: Degree of epithelial dysplasia of OLP lesions from different sites of oral muco

Site	Mild	Moderate	Severe	Total
Buccal mucosa	8	2	0	10
Labial mucosa	1	0	0	1
Buccal and labial	0	1	0	1
Buccal, labial and tongue	1	0	0	1
Labial and gingiva	1	0	0	1
Palate	0	0	0	0
Tongue	0	0	0	0
Total	11	3	0	14



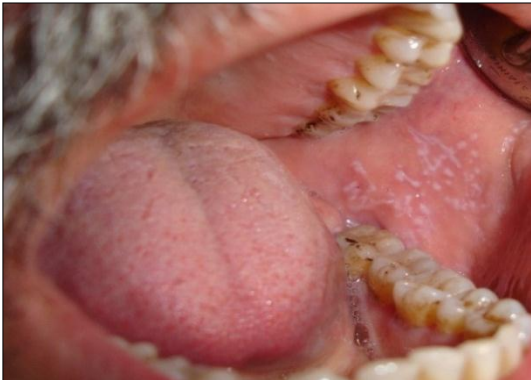

Figure 1: Reticular lichen planus of buccal mucosa



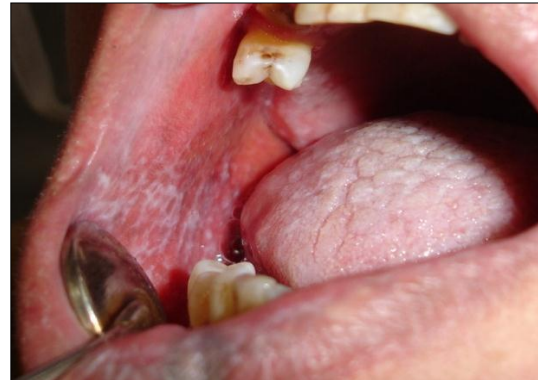

Figure 4: Plaque-like affections of OLP of the palate



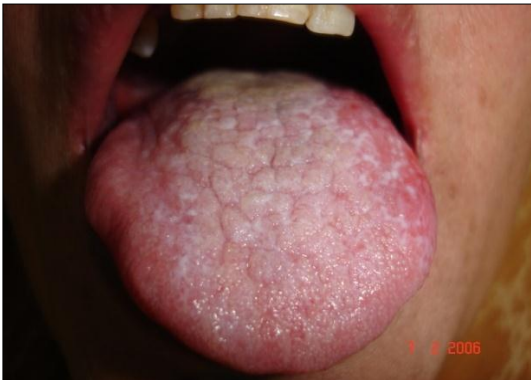

Figure 2: Plaque-like OLP of the tongue dorsum



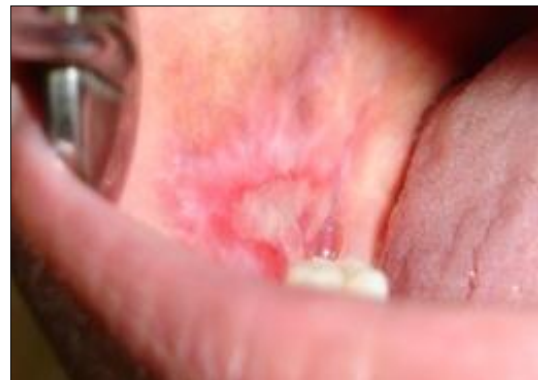

Figure 5: Erosive OLP lesion of the buccal mucosa



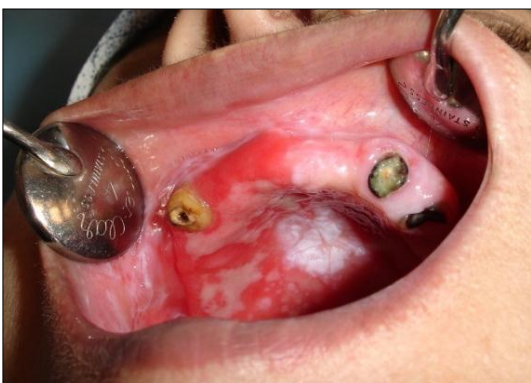

Figure 3: Severe erosive, plaque-like and reticular lichen planus



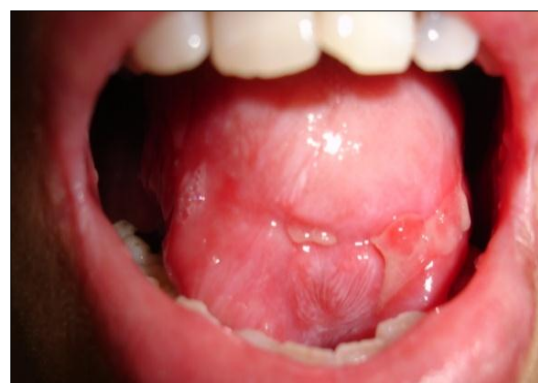

Figure 6: Severe erosive and atrophic OLP of the tongue

DISCUSSION

Oral lichen planus (OLP) is classified according to its clinical presentation into reticular, papular, plaque, bullous, atrophic, erosive, and ulcerative forms⁹. The reticular variety is considered by many studies as the most common form that predominantly affects the buccal mucosa in a network-like fashion composed of cross crossing white or gray lines (Wickham's striae) interspersed with papules or rings⁵.

The diagnosis of reticular lichen planus is often feasible clinically for most of the experienced clinicians, as the distinct characteristic Wickham's striae are clinically evident in a lacework or annular pattern on an inflamed or non-inflamed background¹⁰ and seldom biopsied. The erosive and plaque like forms in many instances require laboratory investigation including biopsy, because they can clinically resemble other oral mucosal conditions including malignancy¹¹.

In the present study (which included the histologically confirmed cases only), all the patients were adults which reflect the rarity of this disease in childhood and there had been slight female preponderance (n=40) than in males (n=32). This finding is consistent with many previous studies^{6, 12}.

It is well known that the clinical course of OLP differs from the cutaneous forms lichen planus¹³. Many investigators had already studied the histological aspects of the early cutaneous lesions versus late lichen planus¹⁴⁻¹⁶, but no such studies has been done in the mouth mainly because of the difficulty of identification of the early lesion and the difficulties in estimating the exact duration of individual lesions of OLP due to the asymptomatic nature of the disease which often lead to a delayed diagnosis of the disease and also due to the variability of oral lesions when compared to cutaneous lesions¹⁷. However, many studies had attempted to explore the cellular subset shift in reticular versus erosive form of the disease¹⁸⁻²⁰.

Unlike the cutaneous lesions (which tend to fade away within 2-3 years, the white forms of oral lichen planus may persist for at least 5 years, furthermore, the erosive forms can persist for up to

15 to 20 years^{6, 21, 22}. Oral lesions may be found in any location of the mouth but favored sites are the buccal mucosa, the tongue and the gingiva, whereas palatal lesions are uncommon. The buccal mucosa is the most frequent site in consistent with previous studies^{10, 21-24}. The lesions are almost always bilateral^{5, 9, 25}.

In the present study, erosive lesions were the most widely biopsied (n=43) due to the fact that clinicians are always alert about erosive cases for the possibility of dysplastic or malignant changes and this fact is evident in our study where none of the reticular lichen planus cases have dysplastic or malignant changes.

Different degrees of epithelial dysplasia were reported by many studies in OLP lesions. However, mild epithelial dysplasia does not indicate that malignant transformation of the OLP is imminent^{12, 26, 27}.

For long time lichen planus of the oral mucosa has been considered a benign condition. In the seventies of the last century, however, the issue has been raised of a possible premalignant nature⁹. Ever since, the literature contains a growing number of papers that confirm the premalignant nature of oral lichen planus²⁸⁻³⁴. Barnard and co-associates examined retrospectively the records of 241 British patients with histologically confirmed lichen planus, and found that most carcinomas at presentation were in areas of erosive and atrophic lichen planus³⁵. It is generally accepted that the malignant transformation or development of malignancy in the presence of oral lichen planus is more likely to occur in atrophic, erosive or ulcerative lesions. It have been suggested that these lesions predisposes to oral mucosal damage from carcinogenic agents^{8, 10}.

In conclusion this study of histopathological changes in OLP lesions indicates that biopsy can be invaluable in monitoring these lesions in regard to malignant transformation.

Conflict of Interest

The authors declare no conflict of interest.

Funding/Support

No Sponsorship funds.

REFERENCES

- 1- Scully C, Elkom M. Lichen planus: review and update on pathogenesis (Review). *J Oral Pathol* 1985;14: 431-58.
- 2- Lauritano D, Arrica M, Lucchese A, Valente M, Pannone G, Lajolo C, Ninivaggi R, Petruzzi M. Oral lichen planus clinical characteristics in Italian patients: a retrospective analysis. *Head Face Med*. 2016 Apr 26;12:18.
- 3- De Moura Castro J.C., Cardozo Pereira A.L., Cabral M.G., Cardoso A.S., Ramos-e-Silva m. (2003): Oral lichen planus part I: epidemiology, clinics, etiology, immunopathogeny, and diagnosis. *Skinmed*. 2:342-7.
- 4- Varghese SS, George GB, Sarojini SB, Vinod S, Mathew P, Mathew DG, Sebastian J, George A. Epidemiology of Oral Lichen Planus in a Cohort of South Indian Population: A Retrospective Study. *J Cancer Prev*. 2016 Mar; 21(1):55-9.
- 5- Shklar G, McCarthy PL. The oral lesions of lichen planus. Observation of 100 cases. *Oral Surg Oral Med Oral Pathol* 1961;14:164-81.
- 6- Edwards P.C., and Kelsch R. Oral lichen planus: clinical presentation and management. *J. Can. Dent. Assoc*. 2002;68: 494-9.
- 7- Shklar G. (1972): Lichen planus as an oral ulcerative disease. *Oral Surg*. 33: 376-388.
- 8- Sanketh DS, Patil S, Swetha B. Oral lichen planus and epithelial dysplasia with lichenoid features: a review and discussion with special reference to diagnosis. *J Investig Clin Dent*. 2016 Jul 21. doi: 10.1111/jicd.12233.
- 9- WHO. Centre for Oral Precancerous Lesions. Definition of leukoplakia and related lesions: an aid to studies on oral precancer. *Oral Surg Oral Med Oral Pathol* 1978;46:518-39.
- 10- De Rossi S.S and Ciarrocca K.N. Lichen planus, lichenoid drug reactions, and lichenoid mucositis. *Dent. Clin. N. Am*. 2005;49: 77-89.
- 11- Myers S.L., Rhodus N.L., Parsons H.M., Hodges J.S. and Kaimal S. A retrospective survey of oral lichenoid lesions: revisiting the diagnostic process for oral lichen planus. *Oral Surg. Oral Med. Oral Pathol Oral Radiol. Endod*. 2002;93: 676-81.
- 12- Mankapure PK1, Humbe JG, Mandale MS, Bhavthankar JD. Clinical profile of 108 cases of oral lichen planus. *J Oral Sci*. 2016;58 (1):43-7.
- 13- Thorn JJ, Holmstrup P, Rindum J, Pindborg JJ. Course of various clinical forms of oral lichen planus. A prospective follow-up study of 611 patients. *J Oral Pathol*. 1988 May; 17(5):213-8.
- 14- De Panfilis G, Manara G, Ferrari C, Manfredi G, Allegra F. Imbalance in phenotypic expression of T cell subpopulations during different evolutionary stages of lichen planus lesions. *Acta Derm Venereol*. 1983; 63(5): 369-75
- 15- Gomes MA, Schmitt DS, Souteyrand P, Ohrt C, Brochier J, Thivolet J. . Lichen planus and chronic graft-versus-host reaction. In situ identification of immunocompetent cell phenotypes. *J Cutan Pathol*. 1982 Aug;9(4):249-57.
- 16- Bugatti L, Filosa G. Dermoscopy of lichen planus-like keratosis: a model of inflammatory regression. *J Eur Acad Dermatol Venereol*. 2007 Nov;21(10):1392-7
- 17- Bagán-Sebastián JV, Milián-Masanet MA, Peñarrocha-Diago M, Jiménez Y A clinical study of 205 patients with oral lichen planus. *J Oral Maxillofac Surg*. 1992 Feb;50(2): 116-8.
- 18- Irani S, Esfahani AM, Ghorbani A. Dysplastic change rate in cases of oral lichen planus: A retrospective study of 112 cases in an Iranian population. *J Oral Maxillofac Pathol*. 2016 Sep-Dec;20(3):395-399.
- 19- Carrozzo M, Brocchetto R, Carbone M, Gandolfo S, Garzino P, Cascio G. Phenotypic analysis of peripheral blood cell immunity in Italian patients with different varieties of oral lichen planus. *Bull Group Int Rech Sci Stomatol Odontol*. 1996 Feb-Mar;39 (1-2):33-8.
- 20- Sugerman PB, Voltz MJ, Savage NW, Basford KE, Seymour GJ. Phenotypic and functional analysis of peripheral blood lymphocytes in oral lichen planus. *J Oral Pathol Med*. 1992 Nov;21(10):445-50.
- 21- Goldblum OM : Lichen planus. *Skin Med*. 2002;1:52-53.
- 22- Ingafou M, Leao JC, Porter SR, Scully C. Oral lichen planus: a retrospective study of 690 British patients. *Oral Dis*. 2006 Sep;12(5):463-8.
- 23- Jungell P. Oral lichen planus. A review. *Int J Oral Maxillofac. Surg*. 1991;20: 129-135.
- 24- Brown RS, Bottomley WK, Puente E, Lavigne GJ. A retrospective evaluation of 193 patients with oral lichen planus. *J Oral Pathol Med*. 1993 Feb;22(2):69-72.
- 25- Werneck JT, Costa Tde O, Stibich CA, Leite CA, Dias EP, Silva Junior A. Oral lichen planus: study of 21 cases. *An Bras Dermatol*. 2015 May;90(3):321-6.
- 26- Andreasen J.O. (1968): Oral lichen planus. II. A histological evaluation of ninety-seven cases. *Oral Surg*. 25: 158-166.
- 27- Miri-Moghaddam M, Kadeh H. Immunohistochemical Expression of Stromelysin-2 (St-2) In Patients with Oral Lichen Planus and Its Clinical Significance. *J Dent (Shiraz)*. 2016 Sep;17(3 Suppl):250-255.
- 28- Kaugars G.E., Svirsky J.A. An update on the dysplastic/carcinomatous transformation of oral lichen planus. *J. oral Med*. 1982;137:75-79.
- 29- Pogrel M.A. and Weldon L.L. Carcinoma arising in erosive lichen planus in the midline of the dorsum of the tongue. *Oral Surg*. 1983;55: 62-66.
- 30- Lind P.O., Koppang H.S., and Aas E. (1985): Malignant transformation in oral lichen planus. *Int. J. Oral Surg*. 14: 509-516.
- 31- Silverman SJ, Gorsky M, Lozada-Nur F. A prospective follow-up study of 570 patients with oral lichen planus: persistence, remission, and malignant association. *Oral Surg Oral Med Oral Pathol* 1985;60:30-4.

- 32- Kaplan B. and Barnes L. Oral lichen planus and squamous cell carcinoma: case report and update of the literature. Arch. Otolaryngol. Head Neck Surg. 1985;111:543-547
- 33- Holmstrup P, Thorn JJ, Rindum J, Pindborg JJ. Malignant development of lichen planus-affected oral mucosa. J Oral Pathol 1988;17:219-25.
- 34- Silverman S. Jr, Gorsky M., Lozada-Nur F. and Giannotti K. A prospective study of findings and management in 214 patients with oral lichen planus. Oral Surg. Oral Med. Oral Pathol. 1991;72:665-670.
- 35- Barnard N.A., Scully C., Eveson J.W., et al. Oral cancer development in patients with oral lichen planus. J. Oral Pathol. Med. 1993;22:421-424.